

How the radiologist can help the physician?

Pierre Journeau

Reference centre for skeletal bone diseases Pediatric Orthopedic surgery department







Disclosures

Consultant for

- ❖ Sanofi
- **❖** Biomarin
- Orthopediatrics
- Orthofix





Enzyme deficiency

Glycosamino-glycanes (GAG) accumulation in lysosomes

Chondroblasts

Bone side effects

Fibroblasts

connective soft tissues



Joint

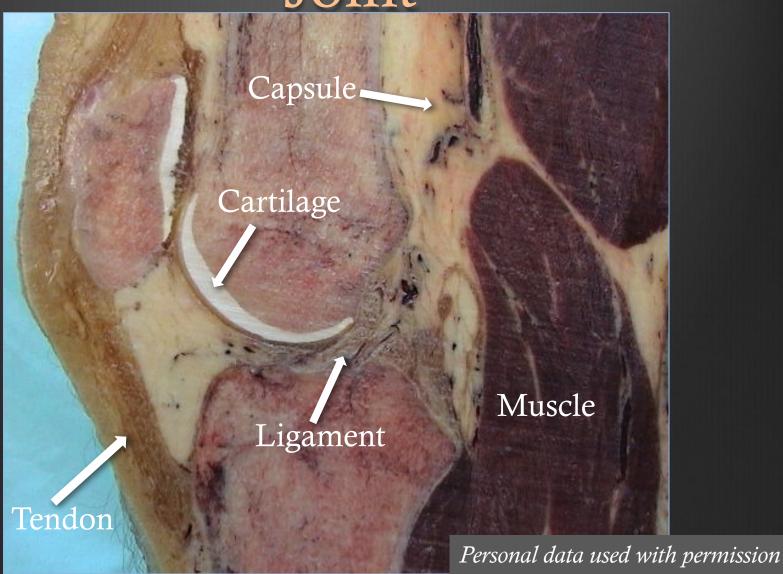





Bone side effects

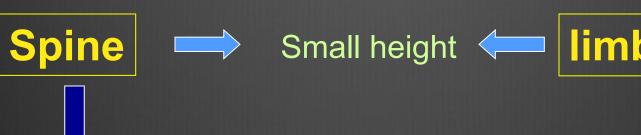

T12, L1 deforrmity

Kyphosis

Odontoideum hypoplasia

Spinal canal narrowing

Cervical spine instability

Myelopathy



Hips dysplasia

Genu valgum

Hand deformities

Joints stiffness



Typical dysostosis multiplex

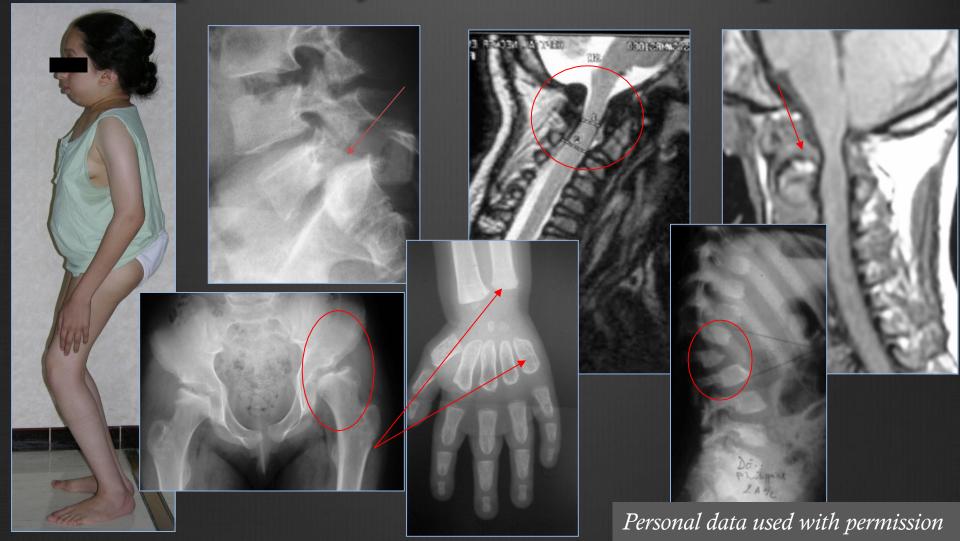



But in some clinical cases...





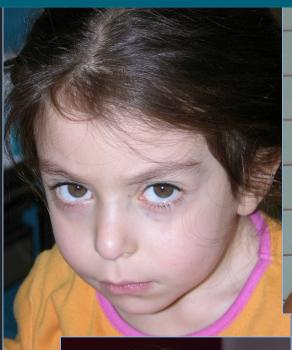





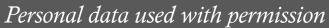

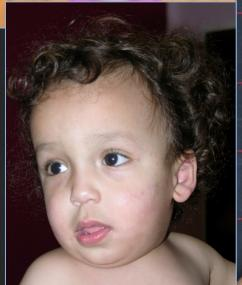

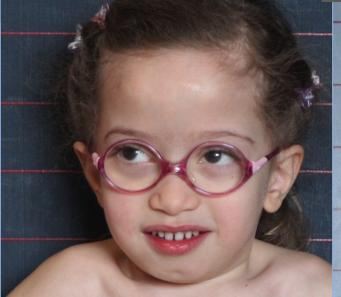

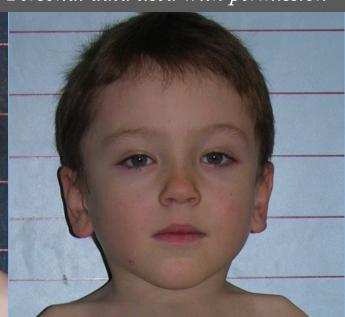



What is their common point?...



Absence of face dysmophy....

However....





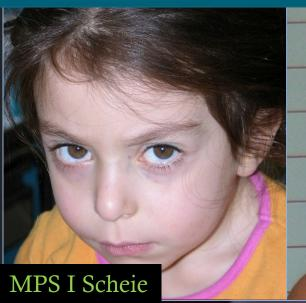





Personal data used with permission

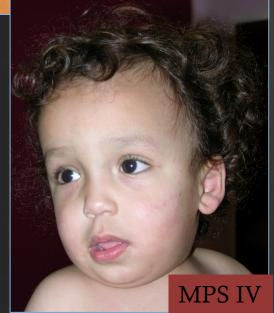

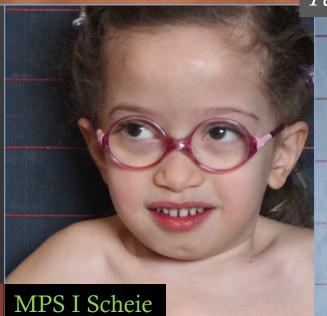

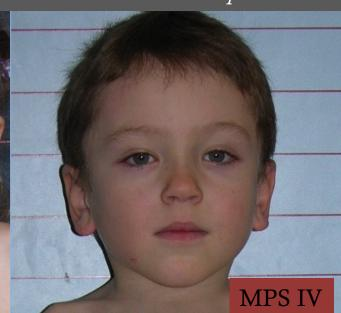



Physical examination...



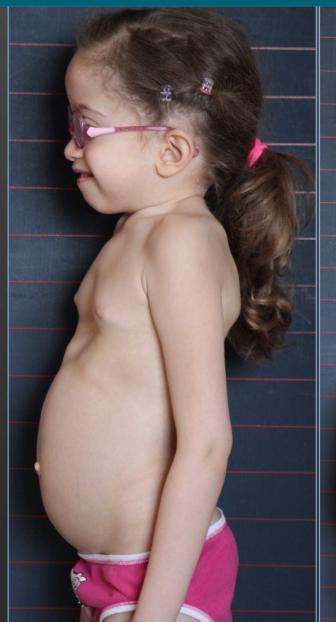





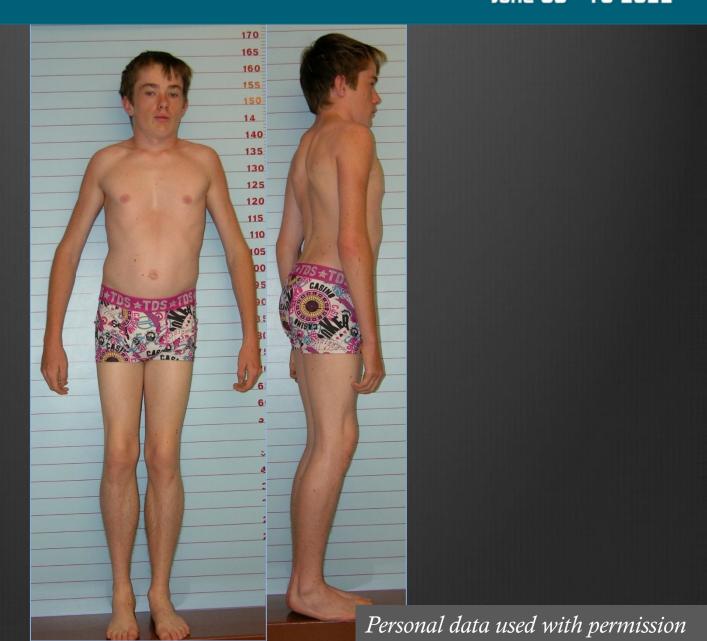



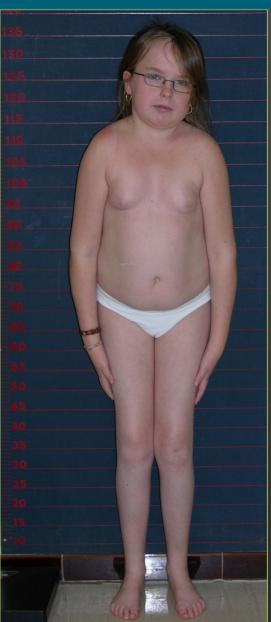



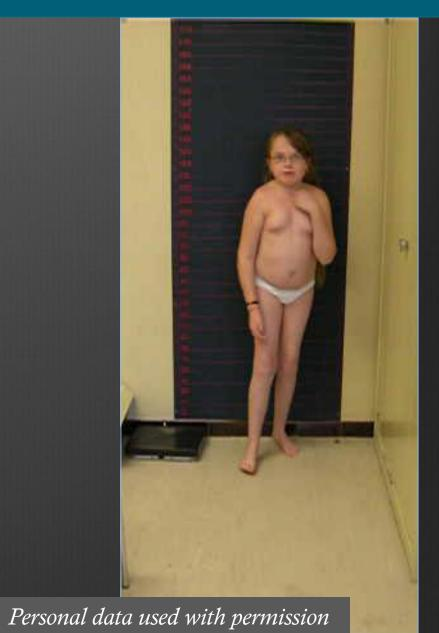



What is their common point?...



Limited joint mobility and short stature...

However...



... There is sometimes « hyperlaxity»...

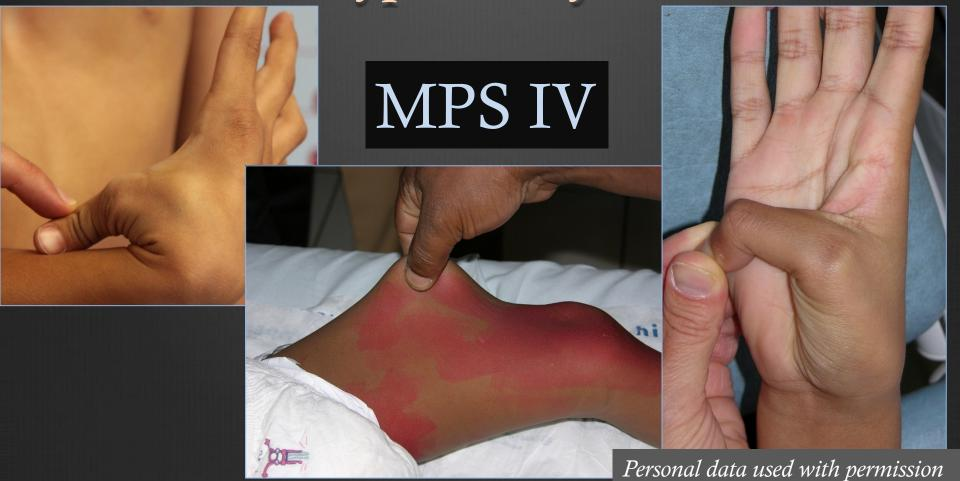



And don't forget the others physical signs...



AP deviation of lower limbs

- ⊕Genu valgum
 - & Proximal part of tibia
 - Femur less often
- MPS I, IV and VI

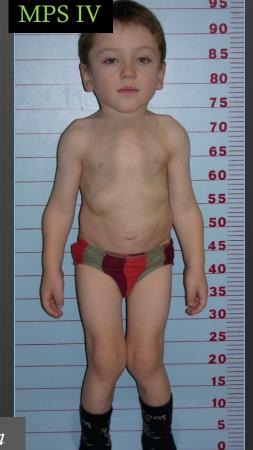

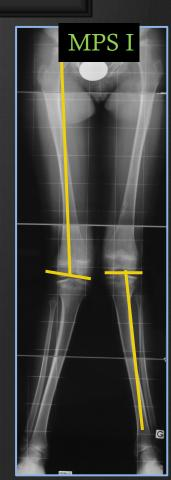



Carpal tunnel syndrome

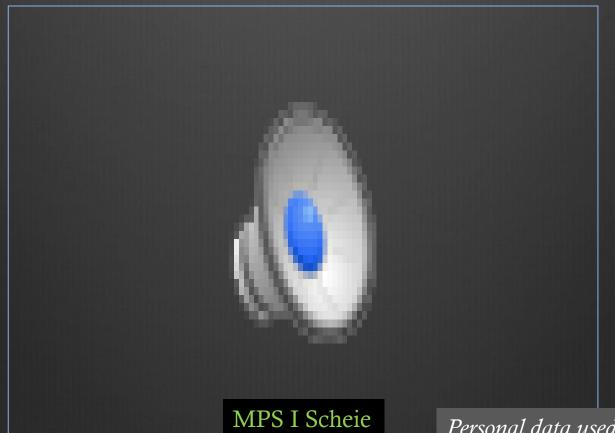

Personal data used with permission



Carpal tunnel syndrome

Mechanisms

- Height decrease of the wrist
- Carpal ligament thickeness
- Synovitis hypertrophy

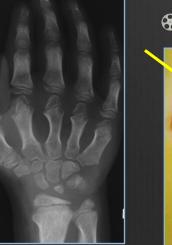

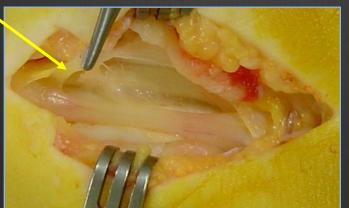

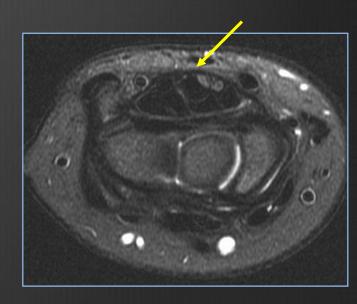

Personal data used with permission



Full neurological examination

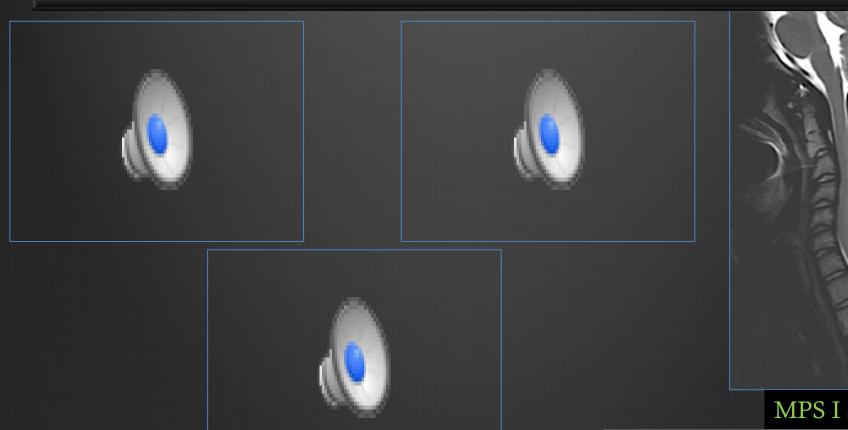

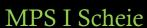

Personal data used with permission



Why the X-rays are crucial?

What are the essential X-rays?





Personal data used with permission